



Expression of aquaporin8 in human astrocytomas: Correlation with pathologic grade



Shu-juan Zhu, Ke-jian Wang¹, Sheng-wei Gan¹, Jin Xu¹, Shi-ye Xu¹, Shan-quan Sun^{*}

Institute of Neurobiological Sciences, Faculty of Basic Medical Science of Chongqing Medical University, Medical College Road 1, YuanJiaGang, YuZhong District, Chongqing 400016, People's Republic of China

ARTICLE INFO

Article history:

Received 9 September 2013

Available online 18 September 2013

Keywords:

Aquaporin-8

Astrocytic tumors

Pathologic grade

ABSTRACT

Aquaporin8 (AQP8), a member of the aquaporin (AQP) protein family, is weakly distributed in mammalian brains. Previous studies on AQP8 have focused mainly on the digestive and the reproductive systems. AQP8 has a pivotal role in keeping the fluid and electrolyte balance. In this study, we investigated the expression changes of AQP8 in 75 cases of human brain astrocytic tumors using immunohistochemistry, Western blotting, and reverse transcription polymerase chain reaction. The results demonstrated that AQP8 was mainly distributed in the cytoplasm of astrocytoma cells. The expression levels and immunoreactive score of AQP8 protein and mRNA increased in low-grade astrocytomas, and further increased in high-grade astrocytomas, especially in glioblastoma. Therefore, AQP8 may contribute to the proliferation of astrocytomas, and may be a biomarker and candidate therapy target for patients with astrocytomas.

Crown Copyright © 2013 Published by Elsevier Inc. All rights reserved.

1. Introduction

Astrocytomas are the most common primary brain tumors [1]. However, the pathological mechanisms of astrocytoma proliferation and growth are still unclear. Previous studies [2] have demonstrated three main variables that differentiate tumors from normal tissues: water content, regressive events, and vascular architecture. Most types of brain tumor typically exhibit increased water content due to increased cellularity [2]. Water crosses the plasma membrane through one of the following ways: directly through the lipid bilayer (a slow, unregulated process), or via protein water channels termed as aquaporins (AQPs). AQPs may accelerate glioma cell migration by facilitating rapid changes in cell volume that accompany the changes in cell shape. Within this family, the expression and role of AQP8 are still unknown in astrocytic tumors. Moreover, we investigated the expression pattern of AQP8 using immunohistochemistry (IHC), Western blotting, and reverse transcription polymerase chain reaction (RT-PCR) in different pathological grades of human astrocytic tumor tissues in this study.

2. Materials and methods

2.1. Patients and tumor specimens

Astrocytoma samples were obtained by surgical resection of tumors in patients at the Neurosurgical Department of the First

Affiliated Hospital of Chongqing Medical University, Chongqing, China, from January 2008 to August 2012. The ages of the patients ranged from 15 to 75 years old. For this study, the pathologic grades of astrocytic tumors were established upon examination by a neuropathologist using the 2000 World Health Organization criteria. The pathological grades of the 75 tumor specimens were defined as follows: 9 cases of grade I, 20 cases of grade II, including 14 diffused fibrillary astrocytomas, 4 protoplasmic astrocytomas, and 2 gemistocytic astrocytomas; 25 cases of grade III, all anaplastic astrocytomas; and 21 cases of grade IV, all glioblastomas.

None of the patients received chemotherapy or radiotherapy before the procedure. The specimen bank of Chongqing Medical University provided five cases of normal brain tissue as control comparators.

This study was conducted in accordance with the Declaration of Helsinki. Procedures were approved by the ethics committee of the Department of Medical Research, Chongqing Medical University. Informed consent was obtained from the patients or from a family member previously designated by the patient if the patient was unable to provide consent.

The tissues were divided into two portions. One portion was fixed in 4% paraformaldehyde for H&E staining and IHC. The sections stained with H&E were examined to determine the quality and suitability of the tissues for immunostaining. The other fresh portion was frozen in cryovials for the analysis of protein and mRNA expression.

2.2. Immunohistochemistry

Paraffin-embedded specimens were serially cut into 5 µm thick sections for IHC. The sections were deparaffinized, rehydrated,

^{*} Corresponding author. Fax: +86 23 68485868.

E-mail address: sunsq2151@cqmu.edu.cn (S.-q. Sun).

¹ These authors contributed equally to this study.

placed in citrate buffer (pH 6.0), and heated at 98 °C for 25 min to retrieve the antigens. Afterward, a kit (anti-mouse, anti-rabbit or anti-goat) from the ZhongShan Company involving a two-step technique for IHC was used. Sections were treated with 3% hydrogen peroxide for 10 min at room temperature, and then incubated overnight at 4 °C with primary antibody (mouse anti-human AQP8, 1:300, Abcam). After extensive washing with PBS, sections were incubated for 30 min at 37 °C with HRP-conjugated goat anti-mouse secondary antibodies (ZhongShan Company, Beijing, China), and then washed again in PBS. Staining was developed using a DAB kit (ZhongShan Company, Beijing, China). The sections were counterstained with hematoxylin, dehydrated, and then mounted. Control sections were prepared in parallel with omission of the primary antibody.

2.3. Staining interpretation and quantification of immunoreactivity for AQP8

The staining results were evaluated in a double-blinded manner by two independent neuropathologists. A third independent neuropathologist blinded to the experiment and patients would be asked to examine the sections if a dispute emerged in scoring the same section. Brown staining exhibited positive immunoreactivity for AQP. Five sections were selected from each sample. For the measurement of the AQP8 immunoreactivity score (IRS) in astrocytic tumors, 200 cells in the strongest immunoreactive region of every section were counted in 5–10 adjacent high-powered fields at 200 \times magnification. According to the method described by Friedrich et al. [3], the AQP8 IRS was determined by semiquantitative assessment. The AQP8 IRS was obtained by multiplying the values of the AQP8-positive cell percentage (0, <1%; 1, 1–25%; 2, 26–50%; 3, 51–75%; 4, >75%).

2.4. Immunoblotting

Lysates from tissues were prepared in ice-cold lysis buffer containing a cocktail of protease inhibitors (Sigma–Aldrich, St. Louis, Mo, USA). Crude protein lysates (50 μ g) were separated on 12% SDS–PAGE gel, transferred to a nitrocellulose membrane (Bio-Rad), and then blocked for 2 h with 5% nonfat powdered milk dissolved in tris-buffered saline with 0.05% Tween 20 at RT with shaking. The following commercial antibodies were used for Western blot analysis: mouse monoclonal anti-AQP8 antibody (1:1200; Abcam) and anti- β -actin antibody (1:5000; Sigma, USA). Anti-mouse horseradish peroxidase-conjugated secondary antibodies (Sigma, USA) were used at 1:3000. Immunoreactive bands were visualized using a DAB kit (ZhongShan, Beijing, China).

2.5. RT-PCR

Total RNA from both normal brain and tumor specimens was isolated using the Trizol reagent (Invitrogen, Carlsbad, CA, USA). First-strand cDNA synthesis was performed using Superscript III reverse-transcriptase (Invitrogen) to transcribe poly(A)⁺ RNA with oligo (dT)₁₈ as primers. PCR was carried out using the Taq DNA Polymerase kit (TaKaRa, Dalian, China). The sequences of the PCR primers used were as follows: AQP8 gene 5'-tcctgaggagaggtctgga-3' (sense) and 5'-agaggcccttctgtcttc-3' (antisense), providing a product of 159 bp. The internal loading control was β -actin, and PCR primers were 5'-ctgccgcatctcttctc-3' (sense) and 5'-ctctctgtctgtgatccacat-3' (antisense), providing a product of 398 bp. PCR was performed as follows: initial denaturation at 94 °C for 2 min; 35 cycles of denaturation at 94 °C for 30 s, annealing at 54 °C for 20 s, and elongation at 72 °C for 20 s; ending with an extension at 72 °C for 2 min, and then cooling and holding

indefinitely at 4 °C. The resulting PCR products were visualized after separation on a 1.5% agarose gel.

2.6. Bands analysis for immunoblotting and RT-PCR

The optical densities of the AQP8 and β -actin bands were quantitatively analyzed with gel densitometry (Bio-Rad, Hercules, USA). Statistical data were obtained using AQP8/ β -actin. The western and mRNA bands were quantified by gel densitometry (Bio-Rad, Hercules, USA). The value of the individual AQP protein (or mRNA) band was divided by the value for β -actin for the same sample, and the ratio of protein: β -actin for each sample was obtained. Bands were normalized with the β -actin loading control, and each group was normalized to the ratio of the corresponding control for analysis.

2.7. Statistical analysis

All statistical analysis was performed with the SPSS 13.0 software package (Chicago, IL, USA). Values are presented as means \pm SD. Differences of AQP8 expression in the specimens of different pathologic groups were compared using analysis of variance (ANOVA); and then, Tamhane's *t*2 test was used to compare differences between groups produced by ANOVA. All reported *p*-values were two-sided. Differences were considered to be statistically significant at *p* < 0.05.

3. Results

3.1. AQP8 protein expression

The IHC results showed that AQP8 was mainly detected in the cytoplasm in normal brain tissue and tumor cells. In anaplastic astrocytoma tissue, AQP8 labeling was found in cytomembrane of a few tumor cells. AQP8 labeling was found in almost all glioblastoma cells. However, AQP8 positive cells in grade II were scattered (Fig. 1A–E). In addition, we also found that the IRS of AQP8 in astrocytic tumors was higher (*p* < 0.05) compared with the normal brain tissues. AQP8 expression is still the strongest elevated in glioblastoma. For the 75 cases of tumor specimens, the IRS of AQP8 increased significantly in low-grade tumor tissues (grade I, *p* = 0.015; grade II, *p* = 0.011), and then increased further in high-grade tumor tissues (grade III, *p* = 0.011; grade IV, *p* = 0.008), especially in glioblastoma. Compared with the normal brain tissues (0.8 \pm 0.06), the IRS of AQP8 in tumor tissues increased to 1.7 \pm 0.11 (grade I), 2.2 \pm 0.24 (grade II), 5.3 \pm 0.38 (grade III), and 7.6 \pm 0.61 (grade IV) (Fig. 2).

To further quantitatively analyze the expression of AQP8 protein, Western blotting was used to detect the level of AQP8 protein in tumor and normal brain specimens. Compared with normal brain tissues, the level of AQP8 protein in the tumor specimens increased to 181.94 \pm 11.41 for grade I, 194.28 \pm 12.43 for grade II, 302.23 \pm 32.56 for grade III, and 327.36 \pm 33.58 for grade IV (Fig. 3). However, no significant correlations were found between the expression levels of AQP8 protein and age, gender, or tumor site.

3.2. Expression of AQP8 mRNA

To examine the changes in the expression of AQP8 mRNA in tumor tissues with different pathological grades, RT-PCR was used to detect the mRNA level. Compared with normal brain tissues, the expression level of AQP8 mRNA in tumor specimens were stranger (*p* < 0.05). The expression rule of AQP8 mRNA corresponds to the AQP8 protein. The levels of AQP8 mRNA in tumor tissues increased to 188.57 \pm 13.17 for grade I, 214.21 \pm 16.18 for grade II, 377.17 \pm 38.23 for grade III, and 417.32 \pm 40.25 for grade IV tumors

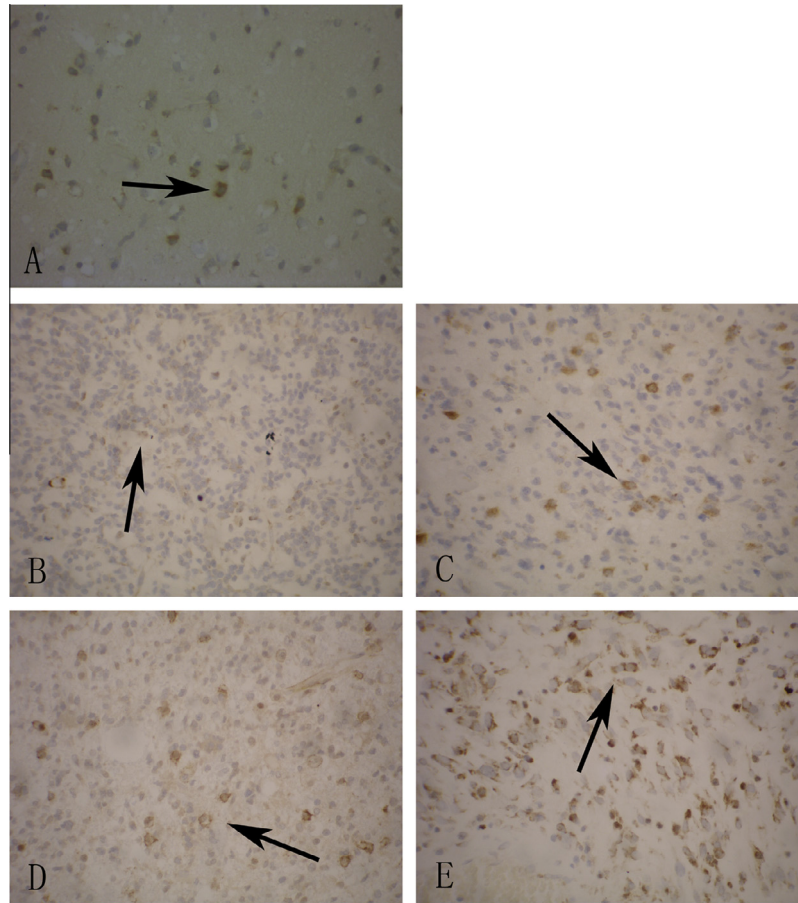

Fig. 1. Representative immunohistochemical detection of AQP-8 in various specimens (A–E) (arrows). (A) normal brain; (B) Pilocytic astrocytoma (grade I); (C) astrocytoma (grade II); (D) anaplastic astrocytoma (grade III); (E) glioblastoma (grade IV). Magnification applied in A–E: 400 \times .

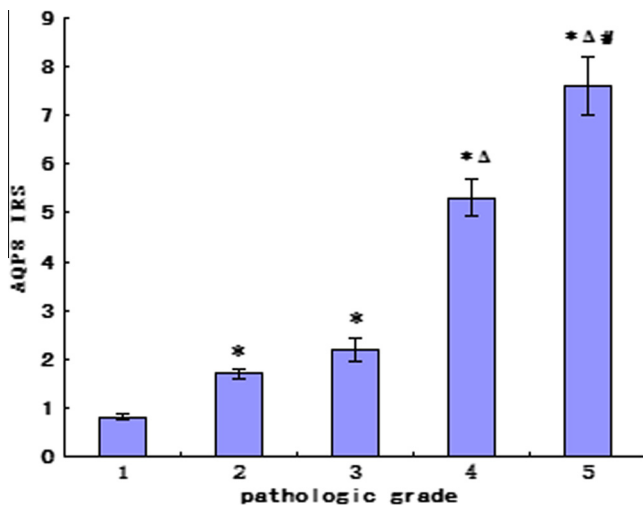

Fig. 2. The IRS of AQP-8 protein in tumor specimens significantly increased ($p < 0.05$). * $p < 0.05$ vs. control group; $\Delta p < 0.05$ grade I vs. grade III, grade II vs. grade III, grade II vs. grade IV, grade I vs. grade IV; # $p < 0.05$ grade III vs. grade IV.

(Fig. 4). However, no significant correlations were found between the expression levels of AQP8 mRNA and age, gender, or tumor site.

4. Discussion

AQPs have been believed to mediate fast and selective water transport [4]. However, some members of the protein family

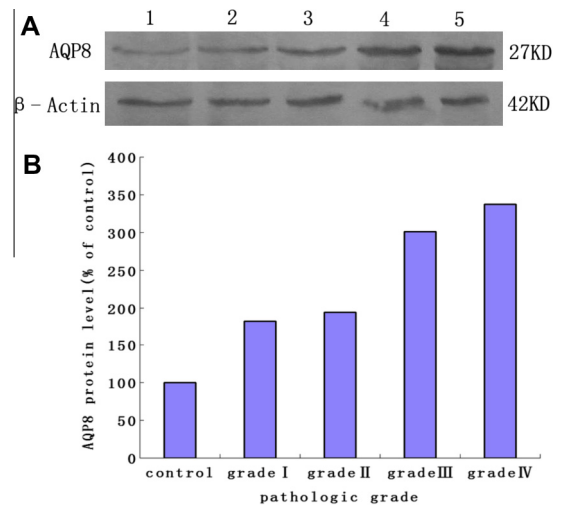

Fig. 3. (A) Representative Western blot for the expression level of AQP-8 protein in various specimens. Lane 1, control; lane 2, pilocytic astrocytoma (grade I); lane 3, astrocytoma (grade II); lane 4, anaplastic astrocytoma (grade III); lane 5, glioblastoma (grade IV). (B) Expression level of AQP8 protein as a percentage of the control level in various pathological grades of astrocytoma.

may have other functions. Aquaporin-8 (AQP8), within the AQP family, is widely expressed in male and female reproductive systems [5], as well as the epithelia of the digestive tract, liver, and pancreas [6]. AQP8, as well as AQP3 and AQP5, had similar distribution pattern in piriform cortex, choroid plexus, hippocampus,

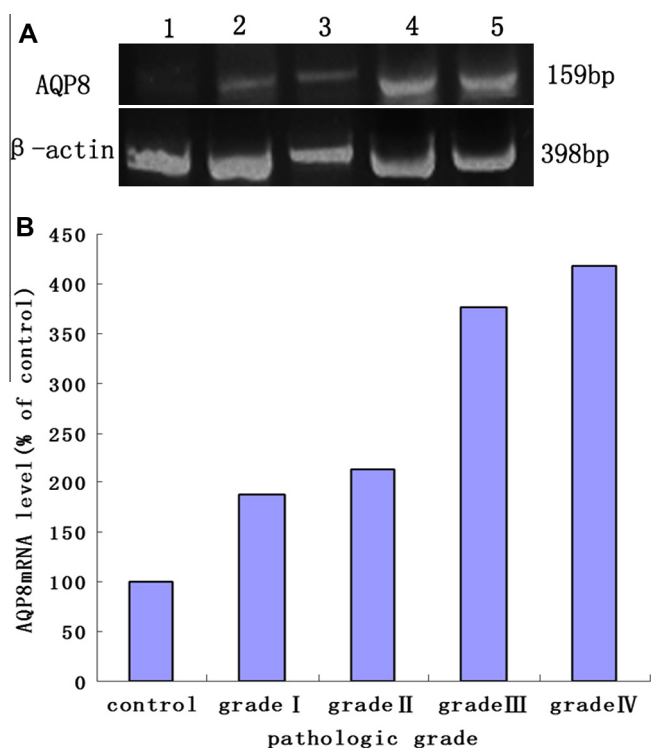

Fig. 4. (A) Representative reverse transcription PCR for AQP8 mRNA in different specimens. Lane 1, normal brain; lane 2, pilocytic astrocytoma (grade I); lane 3, astrocytoma (grade II); lane 4, anaplastic astrocytoma (grade III); lane 5, glioblastoma (grade IV). (B) The expression level of AQP8 mRNA as a percentage of the control level in various pathological grades of astrocytoma significantly increased in low-grade astrocytomas, and further increased in high-grade astrocytomas.

and dorsal thalamus in rat brain [7]. The location and physiopathologic functions of AQP8 in brain tumors are largely unknown. In the present study, we reported the expression pattern of AQP8 in different pathologic grades of 75 human astrocytoma tumor samples. We found that tumor cells overexpressed AQP8 with an intracellular distribution, especially glioblastoma. The location of AQP8 is different from that of AQP1 [8] and AQP9 [9]. Furthermore, AQP8 positive cells in grade II were scattered, which is different from those in grade III and grade IV. The type of positive cells in grade II astrocytoma must be identified in further study. Taken together, the expression levels of the AQP8 protein and mRNA significantly increased in low-grade astrocytomas, and further increased in high-grade astrocytomas, compared with normal brain tissue. AQP8 protein and mRNA expression are strongly elevated in glioblastoma tissues. This finding suggests that AQP8 overexpression may contribute to the proliferation and growth of astrocytomas with AQP1 and AQP9 [3,8–10]. However, the molecular mechanism of water transfer and the pathophysiological roles of AQP8 during the growth of astrocytomas have not been fully established yet.

AQP8 channels have been identified in the inner mitochondrial membrane of various tissues [11,12]. An experiment by Calamita et al. [13] showed that water transport by AQP8 has a crucial role in the rapid swelling of the mitochondria. Yang et al. [14] later provide evidence that the rapid volume equilibration in the mitochondria in response to an osmotic gradient is due to its small size (high surface-to-volume ratio) rather than the high intrinsic membrane water permeability from wild-type and AQP8 null mice and rat. Saparov et al. reported that AQP8 both transports water and participates in ammonia transport very efficiently [15]. AQP8 can rescue the growth of defective yeast in ammo-

nium uptake, suggesting that the protein is involved in the NH_3 transport. In physiological concentrations AQP8 may augment the basal NH_3 conductivity 3- to 5- fold [15]. Soria et al. [16,17] recently demonstrated that AQP8-mediated mitochondrial movement of formamide was significantly higher than that of water. These data suggest that ammonia transport may be the main function of AQP8.

The concept of intracellular alkalinization, as an early event during malignant transformation, has been demonstrated in many cell types [18]. In previous reports, we found that the expression of inwardly rectifying K^+ channel 4.1 (Kir4.1) significantly increased with ascending pathologic grade of astrocytoma [19]. It exchanges intracellular H^+ for Na^+ from the extracellular space relying on Na^+/K^+ ATPase and Na^+/H^+ exchange, causing intracellular alkalinization. There was clear evidence that in astrocytic tumors, especially glioblastoma, expression of AQP8 appeared to be much stronger than in normal brain tissue. Up-regulated AQP8 in astrocytomas may have an important role in the maintenance of acid-base equilibrium during the growth and proliferation of astrocytic tumors with Kir4.1.

In summary, our findings showed that the expression of AQP8 was related to the pathological grade of astrocytomas, and that AQP8 may have an important role in malignant progression of brain astrocytic tumors.

Acknowledgments

We would like to thank the tissue contributors very much. We also would like to thank professor Xiao-chuan Sun in the surgery department of the First affiliated hospital of Chongqing Medical University for providing the specimens. This work was supported by the National Natural Science Foundation (No. 30771109) in China, and Faculty of Basic Medical Science of Chongqing Medical University.

References

- [1] T.S. Surawicz, B.J. McCarthy, V. Kupelian, et al., Descriptive epidemiology of primary brain and CNS tumors: results from the central brain tumor registry of the United States, 1990–1994, *Neuro-oncology* 1 (1999) 14–25.
- [2] A. Del Sole, A. Falini, L. Ravasi, et al., Anatomical and biochemical investigation of primary brain tumours, *Eur. J. Nucl. Med. Mol. I* 28 (2001) 1851–1872.
- [3] M. Friedrich, C. Villena-Heinsen, K. Reitnauer, et al., Malignancies of the uterine corpus and immunoreactivity score of the DNA “mismatch-repair” enzyme human Mut-S-homologon-2, *J. Histochem. Cytochem.* 47 (1999) 113–118.
- [4] L.S. King, D. Kozono, P. Agre, From structure to disease: the evolving tale of aquaporin biology, *Nat. Rev. Mol. Cell. Biol.* 5 (2004) 687–698.
- [5] W. Su, Y. Qiao, F. Yi, et al., Increased female fertility in aquaporin 8-deficient mice, *IUBMB Life* 62 (2010) 852–857.
- [6] S. Magdeldin, H. Li, Y. Yoshida, et al., Differential proteomic shotgun analysis elucidates involvement of water channel aquaporin 8 in presence of α -amylase in the colon, *J. Proteome Res.* 9 (2010) 6635–6646.
- [7] M. Yang, F. Gao, H. Liu, et al., Immunolocalization of aquaporins in rat brain, *Anat. Histol. Embryol.* 40 (2011) 299–306.
- [8] S. Saadoun, M. Papadopoulos, D. Davies, et al., Increased aquaporin 1 water channel expression in human brain tumours, *Br. J. Cancer.* 87 (2002) 621–623.
- [9] G. Tan, S. Sun, D. Yuan, Expression of the water channel protein aquaporin-9 in human astrocytic tumours: correlation with pathological grade, *J. Int. Med. Res.* 36 (2008) 777–782.
- [10] B. Nico, D. Ribatti, Role of aquaporins in cell migration and edema formation in human brain tumors, *Exp. Cell Res.* 317 (2011) 2391–2396.
- [11] J.S. Lee, X. Hou, N. Bishop, et al., Aquaporin-assisted and ER-mediated mitochondrial fission: a hypothesis, *Micron* 47 (2013) 50–58.
- [12] S.M. Molinas, L. Trumper, R.A. Marinelli, Mitochondrial aquaporin-8 in renal proximal tubule cells: evidence for a role in the response to metabolic acidosis, *Am. J. Physiol. Renal Physiol.* 303 (2012) F458–466.
- [13] G. Calamita, D. Ferri, P. Gena, et al., The inner mitochondrial membrane has aquaporin-8 water channels and is highly permeable to water, *J. Biol. Chem.* 280 (2005) 17149–17153.
- [14] B. Yang, D. Zhao, A.S. Verkman, Evidence against functionally significant aquaporin expression in mitochondria, *J. Biol. Chem.* 281 (2006) 16202–16206.
- [15] S.M. Saparov, K. Liu, P. Agre, et al., Fast and selective ammonia transport by aquaporin-8, *J. Biol. Chem.* 282 (2007) 5296–5301.
- [16] L.R. Soria, E. Fanelli, N. Altamura, et al., Aquaporin-8-facilitated mitochondrial ammonia transport, *Biochem. Biophys. Res. Commun.* 393 (2010) 217–221.

- [17] L.R. Soria, J. Marrone, G. Calamita, et al., Ammonia detoxification via ureagenesis in rat hepatocytes involves mitochondrial aquaporin-8 channels, *Hepatology*. 57 (2013) 2061–2071.
- [18] S.J. Reshkin, A. Bellizzi, S. Caldeira, et al., Na⁺/H⁺ exchanger dependent intracellular alkalinization is an early event in malignant transformation and plays an essential role in the development of subsequent transformation-associated phenotypes, *FASEB J.* 14 (2000) 2185–2197.
- [19] G. Tan, S. Sun, D. Yuan, Expression of Kir 4.1 in human astrocytic tumors: correlation with pathologic grade, *Biochem. Biophys. Res. Commun.* 367 (2008) 743–747.